

IMMUNOHISTOCHEMICAL STUDY OF ENTERIC NERVOUS SYSTEM IN DEXAMETHASONE-TREATED RATS

Radmila M. Glišić^{1*}, Maja M. Čakić-Milošević², Mirela M. Ukropina²

University of Kragujevac, Faculty of Science, Department of Biology and Ecology, Radoja Domanovića 12, PO Box 60, 34 000 Kragujevac, Republic of Serbia

² University of Belgrade, Faculty of Biology, Institute of Zoology, Studentski trg 16, 11 000 Belgrade, Republic of Serbia

*Corresponding author; E-mail: rada@kg.ac.rs

(Received February 22, 2018; Accepted March 12, 2018)

ABSTRACT. The gut is supplied with its own nervous system, referred to as the enteric nervous system (ENS). It regulates the various functions of a digestive system such as motility, secretion and digestion and has close interactions with the enteric immune system. The aim of this study was to investigate the alterations of the ENS in dexamethasone-treated rats using two general neuroendocrine markers: protein gene product 9.5 (PGP 9.5) and synaptophysin (SY). As concluded from the changes in a pattern of immunoreexpression of the markers applied, some remodeling of the ENS occurred. Further investigations are needed to elucidate in more details its nature and importance with respect to gastrointestinal complications seen in diabetes.

Keywords: enteric nervous system, dexamethasone, rat.

INTRODUCTION

The neuroendocrine system of the gut is its regulatory system consisting of enteroendocrine cells scattered among the epithelial cells and the neurons and nerve fascicles of the enteric nervous system (ENS), forming a neural network embedded in the wall of the gastrointestinal tract (GIT). The functional classes of enteric neurons are sensory neurons involved in monitoring of the conditions in the gut, interneurons, which integrate this information and motor neurons, either stimulatory or inhibitory, that control motility, secretion and digestion in the gut. In addition, the ENS contains glial cells as well as interstitial cells of Cajal (COSTA *et al.*, 2000; NEZAMI and SRINIVASAN, 2010). The most of the enteric nerve cells are arranged into two mutually interconnected nerve plexuses: myenteric (Auerbach's) and submucosal (Meissner's).

The myenteric plexus is located between the two muscle layers of muscularis externa and is involved in the regulation of relaxation and contraction of the intestinal wall (FURNESS and COSTA, 1987). Its ganglia and interconnecting nerve fibers form a polygonal network (SMITH, 1970). The nerve fibers are divided into primary, secondary and tertiary, where first two are interganglionic, and the latter are ramified into the adjacent muscle layers. In both muscle layers, an aganglionated plexus exists in a form of a dense network of fine nerve fibers oriented parallel to the course of the corresponding smooth muscle cells (WEDEL *et al.*, 1999).

The ganglia of the submucosal plexus are composed of a densely packed neuron bodies, that are surrounded by glial cells and terminal bundles made up of nerve fibers (GULBRANSEN, 2014). The neurons of the submucosal plexus innervate glandular epithelium, muscularis mucosae, intestinal endocrine cells and submucosal blood vessels and are involved in the regulation of mucosal blood flow and epithelial cells function, as well as in the detection of nutrients in the enteric lumen (SANOOP *et al.*, 2012; NEUNLIST and SCHEMANN, 2014).

The ENS acts independently of the central nervous system (CNS) (GOYAL and HIRANO, 1996) and can be considered as the third component of the autonomic nervous system. It acts through local reflexes (FURNESS *et al.*, 1995) and interactions with the autonomous system (FURNESS *et al.*, 2014) and endocrine cells of the tract itself (SCHUTTE *et al.*, 1997; FURNESS, 2016). In addition to the mentioned functions, the ENS is also involved in the regulation of immune and inflammatory processes in the gut (COOKE, 1994).

The enteric neurons perform their activities through more than 25 neurotransmitters (in most neurons several of them being colocalized), such as acetylcholine, serotonin, gastrin, VIP, NO, NPY, galanin, ATP, GABA etc. (GERSHON *et al.*, 1994; MCCONALAGUE and FURNESS, 1994; SONG *et al.*, 1997).

Diabetes mellitus is a disease that causes damage in almost all of the organic systems of animals and humans, leading to numerous and serious health complications. Bearing in mind the role of the ENS in the control of the GIT function, it can be assumed that gastrointestinal symptoms common in patients with diabetes mellitus, such as nausea, vomiting, diarrhea, abdominal pain and constipation (FELDMAN and SCHILLER, 1983; BYTZER *et al.* 2001) might be associated with disturbances of the ENS (EL-SALHY, 2006).

For that reason, the aim of this study was to investigate an alteration in the intensity of the gut wall innervation by ENS in dexamethasone-treated rats, as an experimental model of a prediabetic stage/diabetes mellitus type 2 (MULDER, 1997). The innervation of the gut wall was assessed on the basis of the immunoexpression of the protein gene product 9.5 (PGP 9.5) and synaptophysin (SY) as general markers of neurons and neuroendocrine cells (THOMPSON *et al.*, 1983; CALAKOS and SCHELLER, 1994).

MATERIALS AND METHODS

Animals and tissue preparation

Twenty male Wistar rats (obtained from the vivarium of the Vinča Institute of Nuclear Sciences, Belgrade, Republic of Serbia) aged 30 days were kept in standardized laboratory conditions (a 12/12 h light/dark cycle at 22°C), in metabolic cages. A standard laboratory rat chow diet and tap water were available ad libitum. The animals were randomly allocated into the control (C, 10 rats) and dexamethasone-treated (D, 10 rats) groups. The animals of the group D were injected with dexamethasone dissolved in the saline (2 mg kg⁻¹, i.p. during 12 days) while the rats of the group C received the saline only. After the experimental period, the animals were fasted overnight and sacrificed in a light ether anesthesia. This protocol was approved by the Serbian Animal Use Committee. The experiment was performed according to the rules of animal care proposed by the Serbian Laboratory Animal Science Association.

Preparation of histological sections for immunohistochemistry

The tissue specimens (different parts of the gut - jejunum, ileum, caecum and colon) from all the animals were fixed in Bouin's fluid, embedded in paraffin and cut into 5 µm thick sections. The immunohistochemical examination of the ENS was performed using two

markers - PGP 9.5 and SY. The immunohistochemistry was carried out by the streptavidin-biotin immunoperoxidase technique (LSAB+/HRP kit, Dako, Carpinteria, CA) using the antisera against SY (diluted 1:50, overnight incubation at 4°C; Dako, Carpinteria, CA, Code No. A0010) and PGP 9.5 (diluted 1:25, overnight incubation at 4°C; Dako, Carpinteria, CA, Code No. Z5116), following the manufacturer's recommendations. Visualisation of reaction sites was done by AEC Substrate Chromogen. The sections were then counterstained with hematoxylin. The analysis was performed on the Olympus light microscope at an objective magnification of x 20. The intensity of immunoreaction was semiquantified independently by three observers and presented as strong (+++), moderate (++), weak (+) or no reaction (-).

RESULTS

The results obtained for the immunoreaction of PGP 9.5 and SY are shown in Table 1.

Table 1. Evidence on PGP 9.5- and SY-immunoreactivity in different parts of GIT

| <i>Region</i> | <i>PGP 9.5</i> | | | | <i>SY</i> | | | |
|---------------|----------------|----------|----------|----------|-----------|----------|----------|----------|
| | <i>C</i> | | <i>D</i> | | <i>C</i> | | <i>D</i> | |
| | <i>S</i> | <i>M</i> | <i>S</i> | <i>M</i> | <i>S</i> | <i>M</i> | <i>S</i> | <i>M</i> |
| Jejunum | + | ++ | ++ | +++ | + | ++ | - | +++ |
| Ileum | + / +++ | +++ | ++ / +++ | +++ | + / +++ | +++ | ++ | +++ |
| Caecum | + | ++ | + | +++ | - | + / +++ | + | ++ |
| Colon | + | +++ | + | +++ | ++ | ++ | ++ | +++ |

+++ strong, ++ moderate, + weak, - negative;
S - submucosal plexus, M - myenteric plexus

The immunoreactivity to PGP 9.5

In both jejunal plexuses (submucosal and myenteric) of animals from the D group, the PGP 9.5 immunoreaction was stronger than in the C group (Fig. 1a, b), being particularly prominent in the myenteric plexus. In the ileum, the pattern of immunoreaction was generally similar (Fig. 1c, d). In the myenteric plexus of the caecum, reaction was stronger after treatment with dexamethasone (Fig. 1e, f). In the colon, there was no difference in the intensity of reaction between the groups (Fig. 1g, h). Overall, a stronger PGP 9.5-immunoreactivity was recorded in the examined regions of the gut of dexamethasone-treated animals, as compared to the control. In both groups, the part of the gut that showed the most prominent reaction was the ileum. In all animals studied, the strongest reaction was at the level of the myenteric plexus.

The immunoreactivity to SY

In the myenteric plexus of the jejunum of the dexamethasone-treated rats, SY immunoreaction was stronger than in the control group, but it was absent in submucosal plexus, as opposed to controls with a weak reaction (Fig. 2a, b). In the ileum, the pattern of SY immunoreaction was generally similar in both groups of animals, with the stronger reaction in the myenteric plexus (Fig. 2c, d). In the caecum, a relatively low level of reaction was observed in both groups of rats, with complete absence of immunostaining in the submucosal plexus of the control (Fig. 2e, f). On the contrary, the SY immunoreaction in the colon of both control and dexamethasone-treated animals was generally at the high level

(Fig. 2g, h). Overall, the immunoreactivity to SY was most prominent in the myenteric plexus, in both groups of animals.

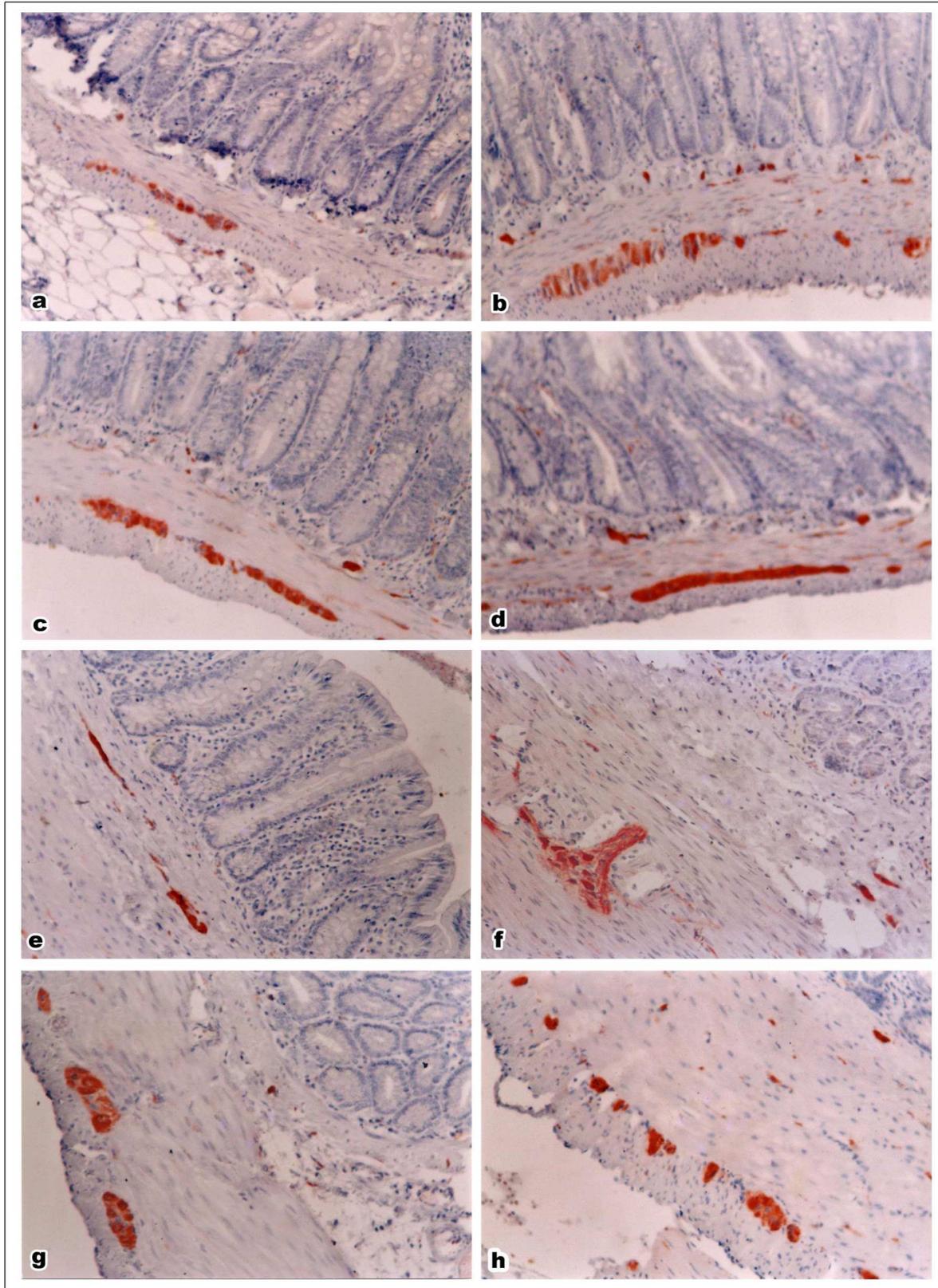

Figure 1. PGP 9.5-immunoreactivity in different parts of the gut in the control (C) and dexamethasone-treated (D) rats: a) jejunum – C rat, b) jejunum – D rat; c) ileum – C rat, d) ileum – D rat; e) caecum – C rat, f) caecum – D rat; g) colon - C rat, h) colon – D rat. x 20

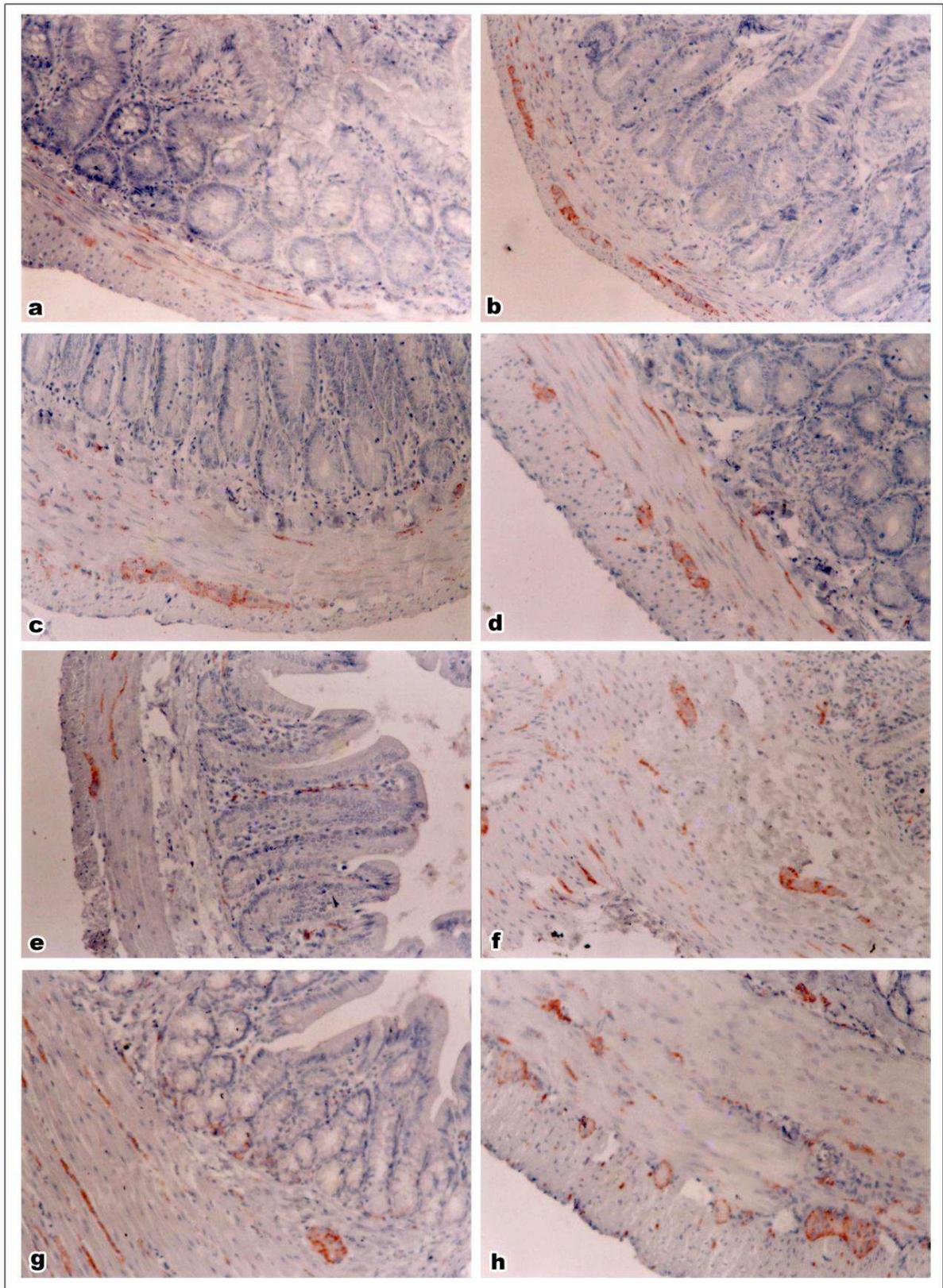

Figure 2. SY-immunoreactivity in different parts of the gut in the control (C) and dexamethasone-treated (D) rats. a) jejunum - C rat, b) jejunum - D rat; c) ileum - C rat, d) ileum - D rat; e) caecum - C rat, f) caecum - D rat; g) colon - C rat, h) colon - D rat. x 20

DISCUSSION

The dexamethasone is a synthetic glucocorticoid frequently used in the therapy of different diseases and conditions including inflammation, bacterial infections, autoimmune diseases, graft versus host disease and even in some forms of cancer (COOK *et al.*, 2016). Unfortunately, the dexamethasone treatment is usually associated with undesirable side-effects, some of which might be serious as the primary disease itself. Previous studies, evaluating effects of the dexamethasone in humans and animals, reported a strong relationship between its use and impaired glucose homeostasis (PAQUOT *et al.*, 1995; KWON and HERMAYER, 2013), which after a prolonged treatment can lead to the development of diabetes mellitus type 2 (OGAWA *et al.*, 1992). Thus, this side-effect makes dexamethasone suitable for use as a diabetogenic agent in different animal models of diabetes (MULDER, 1997; KING, 2012).

Given that gastrointestinal disorders involving motility impairment are relatively common in diabetic patients, this study (as a part of the wider research) was designed to investigate the alterations in the intensity of the ENS innervation of defined regions of small and large intestine, using animal model of dexamethasone-induced prediabetes/diabetes type 2 (MULDER, 1997). Based on the previously reported results (KOKO *et al.*, 2001; GLIŠIĆ *et al.*, 2006), which emerged from the above-mentioned comprehensive research, we already showed that same treatment caused hypoglycemia, glycosuria, increase in plasma and pancreatic insulin levels, as well as the strong hypertrophy and hyperplasia of the pancreatic B cells, together indicating the impaired glucose tolerance and diabetic state.

In order to visualize the ENS elements, we used the immunohistochemical expression of PGP 9.5 and SY as markers (LUNDBERG *et al.*, 1988; CALAKOS and SCHELLER, 1994). Otherwise, the topography and structure of the ENS were investigated in the past mainly using a silver impregnation (KUMAR and PHILLIPS, 1989) and whole mount immunohistochemistry with antibodies against the PGP 9.5 (KRAMMER *et al.*, 1993; WEDEL *et al.*, 1999). The expression of the SY as an integral membrane glycoprotein located on presynaptic vesicles was used for the evaluation of a nerve degeneration or regeneration (OKAJIMA *et al.*, 2000; LI *et al.*, 2010), as a marker for the synaptic density.

The results of this study showed a rather uniform expression of the PGP 9.5 along the investigated gut regions of untreated rats, with only slightly stronger reaction in the myenteric plexus of the ileum and colon. The dexamethasone treatment induced the increase of PGP 9.5-immunoreaction in submucosal plexus of jejunum and ileum, and in myenteric plexus of jejunum and cecum. Thus, after the dexamethasone treatment, the total PGP 9.5-immunoreactivity was stronger than in the control rats. Also, the immunoreactivity was stronger in the segments of the small intestine than in those of the large intestine. In respect to the SY-immunoreactivity in the control animals, it varied along the intestinal segments, being mainly stronger in the myenteric plexus of all segments. The treatment with dexamethasone mainly caused the increase of immunoreactivity, except in the submucosal plexus of the jejunum.

In general, the dexamethasone treatment induced increase in the PGP 9.5- and SY-immunoreactivity in nerve plexuses of intestine regions studied. The increase in the PGP 9.5-immunoreactivity in some parts of the intestine wall could indicate proliferation of neural elements (Lundberg *et al.*, 1988). Similarly, SY expression as a marker for synaptic density (MASLIAH *et al.*, 1990), an increase in the SY-immunoreactivity may suggest a regeneration of neurons and consequently more intensive synaptic transmission (DZIENIS-KORONKIEWICZ *et al.*, 2005).

The more intensive innervation of the intestine wall by the ENS, observed in the animal model of prediabetes/diabetes type 2 used in the present study, may cause more or less

inappropriate activity of the intestine in food processing, such as accentuated secretion, absorption and motility (peristaltic wave). We believe that such changes might lead to digestive disturbances expected to be the most pronounced at the jejunal level, where the most of the food absorption takes place.

In relation to the ENS in diabetes, it is known that changes exist in the enteric neuronal size, number (ZANONI *et al.*, 1997; FURLAN *et al.*, 2002) and morphology (axonal swelling) as well as in the neurotransmitter expression (SPÂNGÉUS *et al.*, 2000; CHANDRASEKHARAN and SRINIVASAN, 2007). It seems that in the initial phase of diabetes there is a loss of neurons, after which the regenerative phase follows (ADEGHATE *et al.*, 2003). Generally, diabetes is associated with the loss of inhibitory neurons and the increase in excitatory neurons (HE *et al.*, 2001; IWASAKI *et al.*, 2006).

The dexamethasone-treated animals in the present study, developed diabetes similar to human diabetes mellitus type 2 (GLIŠIĆ *et al.*, 2006) and changes in the enteric innervation occurred, likely in the direction to neuronal regeneration. This is consistent with the literature data (ADEGHATE *et al.*, 2003; CHANDRASEKHARAN and SRINIVASAN, 2007). It could be a compensatory response to a loss of some type of enteric neurons after the applied treatment.

Generally, the observed changes in the number, density and ultrastructure of the gut endocrine cells in our previous reports (KOKO *et al.*, 2001; GLIŠIĆ *et al.*, 2006; KOKO *et al.*, 2008; GLIŠIĆ *et al.*, 2011) as well as the changes in the ENS in the dexamethasone-treated rats, presented in this study, indicate a likely disturbed bowel motility and secretion. The disturbance of the gut motility and secretion interfere with normal metabolic processes of food digestion, which may lead to impaired glucose homeostasis and the development of other symptoms and complications of diabetes mellitus type 2.

CONCLUSIONS

The evidences obtained from this study showed that the dexamethasone treatment induced changes in the intensity of the ENS innervation of the gut wall, which may be related to digestive dysfunctions commonly seen in diabetes. However, further investigations are needed to elucidate in more details the nature of observed alterations of ENS.

Acknowledgments

This work was performed in the Institute for Medical Research in Belgrade. Thanks are due to Prof. Vesna Koko for her great contribution to organization and realization of the experiment, analysis and discussion of the results obtained and to Mrs. Leposava Jovanović for her excellent technical assistance as well as to Vesna Glišić for proofreading of the text.

References:

- [1] ADEGHATE, E., AL-RAMADI, B., SALEH, A.M., VIJAYARASATHY, C., PONERY, A.S., ARAFAT, K., HOWARTH, F.C., EL-SHARKAWY, T. (2003) Increase in neuronal nitric oxide synthase content of the gastroduodenal tract of diabetic rats. *Cellular and Molecular Life Sciences* **60** (6): 1172–1179. doi: 10.1007/s00018-003-2298-2
- [2] BYTZER, P., TALLEY, N.J., LEEMON, M., YOUNG, L.J., JONES, M.P., HOROWITZ, M. (2001): Prevalence of gastrointestinal symptoms associated with diabetes mellitus: a

- population-based survey of 15,000 adults. *Archives of internal medicine* **161** (16): 1989-1996. doi: 10.1001/archinte.161.16.1989
- [3] CALAKOS, N., SCHELLER, R.H. (1994): Vesicle-associated membrane protein and synaptophysin are associated on the synaptic vesicle. *Journal of Biological Chemistry* **269** (40): 24534-7. <http://www.jbc.org/content/269/40/24534.abstract> Accessed 27 May 2018.
- [4] CHANDRASEKHARAN, B., SRINIVASAN, S. (2007): Diabetes and the enteric nervous system. *Neurogastroenterology and Motility* **19** (12): 951–960. doi: 10.1111/j.1365-2982.2007.01023.x
- [5] COOK, M.A., MCDONNELL, M.A., LAKE, A.R., NOWAK, K.A. (2016): Dexamethasone co-medication in cancer patients undergoing chemotherapy causes substantial immunomodulatory effects with implications for chemo-immunotherapy strategies. *Oncoimmunology* **5** (3): e1066062. doi: 10.1080/2162402X.2015.1066062
- [6] COOKE, H.J. (1994): Neuroimmune signaling in regulation of intestinal ion transport. *American Journal of Physiology* **266** (2): G167-78. doi: 10.1152/ajpgi.1994.266.2.G167
- [7] COSTA, M., BROOKES, S.J.H., HENNIG, G.W. (2000): Anatomy and physiology of the enteric nervous system. *Gut* (Suppl IV) **47**: iv15–iv19. doi: 10.1136/gut.47.suppl_4.iv15
- [8] DZIENIS-KORONKIEWICZ, E., DEBEK, W., CHYCZEWSKI, L. (2005): Use of synaptophysin immunohistochemistry in intestinal motility disorders. *European Journal of Pediatric Surgery* **15** (6): 392-398. doi: 10.1055/s-2005-872949
- [9] EL-SALHY, M. (2006): Gut neuroendocrine system in diabetes gastroenteropathy: possible role in pathophysiology and clinical implications. In: Ashley M. Ford (ed.) *Focus on Diabetes Mellitus Research, Chapter V*. Nova Biomedical Books, New York, pp. 79-102.
- [10] FELDMAN, M., SCHILLER, L.R. (1983): Disorders of gastrointestinal motility associated with diabetes mellitus. *Annals of internal medicine* **98** (3): 378-384. doi: 10.7326/0003-4819-98-3-378
- [11] FURLAN, M.M.D.P., MOLINARI, S.L., DE MIRANDA NETO, M.H. (2002): Morphoquantitative effects of acute diabetes on the myenteric neurons of the proximal colon of adult rats. *Arquivos de Neuro-Psiquiatria* **60** (3-A): 576–581. doi: 10.1590/S0004-282X2002000400012
- [12] FURNESS, J.B. (2016): Integrated neural and endocrine control of gastrointestinal function. *Advances in Experimental Medicine and Biology* **891**: 159-173. doi: 10.1007/978-3-319-27592-5_16
- [13] FURNESS, J.B., CALLAGHAN, B.P., RIVERA, L.R, CHO, H.J. (2014): The enteric nervous system and gastrointestinal innervation: integrated local and central control. *Advances in Experimental Medicine and Biology* **817**: 39-71. doi: 10.1007/978-1-4939-0897-4_3
- [14] FURNESS, J.B., COSTA, M. (1987): *The enteric nervous system*. Churchill Livingstone, Edinburgh.
- [15] FURNESS, J.B., JOHNSON, P.J., POMOLO, S., BORNSTEIN, J.C. (1995): Evidence that enteric motility reflexes can be initiated through entirely intrinsic mechanisms in the guinea-pig small intestine. *Neurogastroenterology and motility* **7** (2): 89-96. doi: 10.1111/j.1365-2982.1995.tb00213.x/

- [16] GERSHON, M.D., KIRCHGESSNER, A.L., WADE, P.R. (1994): Functional anatomy of the enteric nervous system. In: Johnson, L.R. (ed.) *Physiology of the gastrointestinal tract. 3rd edition*. New York, Raven Press, pp. 381-422.
- [17] GLIŠIĆ, R., KOKO, V., TODOROVIĆ, V., DRNDAREVIĆ, N., CVJIĆ, G. (2006): Serotonin-producing enterochromaffin (EC) cells of gastrointestinal mucosa in dexamethasone-treated rats. *Regulatory Peptides* **136** (1-3): 30-39. doi: 10.1016/j.regpep.2006.04.019
- [18] GLIŠIĆ, R., KOKO, V., CVJIĆ, G., ČAKIĆ-MILOŠEVIĆ, M., OBRADOVIĆ, J. (2011): Cholecystokinin-producing (I) cells of intestinal mucosa in dexamethasone-treated rats. *Regulatory Peptides* **171** (1-3): 6-10. doi: 10.1016/j.regpep.2011.05.012
- [19] GOYAL, R.K., HIRANO, I. (1996): The enteric nervous system. *The New England journal of medicine* **334** (17): 1106-1115. doi: 10.1056/NEJM199604253341707
- [20] GULBRANSEN D.B. (2014): Enteric Glia. Colloquium series on neuroglia in biology and medicine: from physiology to disease. In: Verkhratsky, A., Vladimir Parpura, V. (eds) *Colloquium Digital Library of Life Sciences*. Morgan & Claypool, Life Sciences.
- [21] HE, C.L., SOFFER, E.E., FERRIS, C.D., WALSH, R.M., SZURSZEWSKI, J.H., FARRUGIA, G. (2001): Loss of interstitial cells of Cajal and inhibitory innervation in insulin-dependent diabetes. *Gastroenterology* **121** (2): 427–434. doi: 10.1053/gast.2001.26264
- [22] IWASAKI, H., KAJIMURA, M., OSAWA, S., KANAOKA, S., FURUTA, T., IKUMA, M., HISHIDA, A. (2006): A deficiency of gastric interstitial cells of Cajal accompanied by decreased expression of neuronal nitric oxide synthase and substance P in patients with type 2 diabetes mellitus. *J Gastroenterol* **41** (11): 1076–1087. doi: 10.1007/s00535-006-1909-8
- [23] KING, A.J. (2012): The use of animal models in diabetes research. *Br J Pharmacol* **166** (3): 877-894. doi: 10.1111/j.1476-5381.2012.01911.x
- [24] KOKO, V., GLIŠIĆ, R., TODOROVIĆ, V., DRNDAREVIĆ, N., MITROVIĆ, O. (2008): Glucose-dependent insulinotropic polypeptide producing – K cells in dexamethasone-treated rats. *Journal of Microscopy*, **232** (Pt 3): 493-497. doi: 10.1111/j.1365-2818.2008.02146.x
- [25] KOKO, V., TODOROVIĆ, V., GLIŠIĆ, R., NIKOLIĆ, A. (2001): β -cells in dexamethasone treated rats. *Archive of Oncology (Serbia)* **9** (Suppl 1): 42.
<http://www.onk.ns.ac.rs/archive/Vol9/PDFVol9/V9S1-3-Extended-Abstracts.pdf>
Accessed 27 May 2018.
- [26] KRAMMER, H.J., KARAHAN, S.T., RUMPEL, E., KLINGER, M., KÜHNEL, W. (1993): Immunohistochemical visualization of the enteric nervous system using antibodies against protein gene product (PGP) 9.5. *Ann Anat* **175** (4): 321-325.
doi: 10.1016/S0940-9602(11)80029-4
- [27] KUMAR, D., PHILLIPS, S.F. (1989): Human myenteric plexus: confirmation of unfamiliar structures in adults and neonates. *Gastroenterology* **96** (4): 1021-1028. doi: 10.1016/0016-5085(89)91619-3
- [28] KWON, S., HERMAYER, K.L. (2013): Glucocorticoid-induced hyperglycemia. *Am. J. Med. Sci* **345** (4): 274–277. doi: 10.1097/MAJ.0b013e31828a6a01
- [29] LI, C., LIU, S., GUAN Y., QIAN, W., DU, F., HOU, X. (2010): Long pulse gastric electrical stimulation induces regeneration of myenteric plexus synaptic vesicles in diabetic rats. *Neurogastroenterology & Motility* **22** (4): 453-461.
doi: 10.1111/j.1365-2982.2009.01420.x

- [30] LUNDBERG, L.-M., ALM, P., WHARTON, J., POLAK, J.M. (1988): Protein gene product 9.5 (PGP 9.5). A new neuronal marker visualizing the whole uterine innervation and pregnancy-induced and developmental changes in the guinea pig. *Histochemistry* **90** (1): 9-17. doi: 10.1007/BF00495700
- [31] MASLIAH, E., TERRY, R.D., ALFORD, M., DETERESA, R. (1990): Quantitative immunohistochemistry of synaptophysin in human neocortex: an alternative method to estimate density of presynaptic terminals in paraffin sections. *Journal of Histochemistry & Cytochemistry* **38** (6): 837-844. doi: 10.1177/38.6.2110586
- [32] MCCONALAGUE, K., FURNESS, J.B. (1994): Gastrointestinal neurotransmitters. *Baillière's Clinical Endocrinology and Metabolism* **8** (1): 51-76. doi: 10.1016/S0950-351X(05)80226-5
- [33] MULDER, H. (1997): Expression of islet amyloid polypeptide. Localization and regulation in the pancreatic islets, gastrointestinal tract and sensory nervous system. *PhD thesis*, Department of Experimental Medical Science, Neurogastroenterology Lund University, Lund.
- [34] NEUNLIST, M., SCHEMANN, M. (2014): Nutrient-induced changes in the phenotype and function of the enteric nervous system. *The Journal of Physiology* **592** (14): 2959-2965. doi: 10.1113/jphysiol.2014.272948
- [35] NEZAMI, B.G., SRINIVASAN, S. (2010): Enteric nervous system in the small intestine: pathophysiology and clinical implications. *Current Gastroenterology Reports* **12** (5): 358-365. doi: 10.1007/s11894-010-0129-9
- [36] OGAWA, A., JOHNSON, J.H., OHNEDA, M., MCALLISTER, C.T., INMAN, L., ALAM, T., UNGER, R.H. (1992): Roles of insulin resistance and β -cell dysfunction in dexamethasone-induced diabetes. *The Journal of Clinical Investigation* **90** (2): 497-504. doi: 10.1172/JCI115886
- [37] OKAJIMA, S., SHIRASU, M., HIRASAWA, Y., IDE, C. (2000): Ultrastructural characteristics and synaptophysin immunohistochemistry of regenerating nerve growth cones following traumatic injury to rat peripheral nerve. *The Journal of Reconstructive Microsurgery* **16** (8): 637-642. doi: 10.1055/s-2000-9382
- [38] PAQUOT, N., SCHNEITER, P., JÉQUIER, E., TAPPY, L. (1995): Effects of glucocorticoids and sympathomimetic agents on basal and insulin-stimulated glucose metabolism. *Clinical Physiology* **15** (3): 231-240. doi: 10.1111/j.1475-097X.1995.tb00514.x
- [39] SANOOP, K.S., MRIDUL, G.S., NISHANTH, P.S. (2012): *Gastrointestinal system*. In: Swarnalatha, P.K. (ed). *Physicon - The Reliable Icon in Physiology. Preparatory manual for undergraduates. Chapter 5*. Jaypee Brothers Medical Publishers (P) Ltd. New Delhi, Panama City, London, pp. 92-93.
- [40] SCHUTTE, I.W., AKKERMANS, L.M., KROESE, A.B. (1997): CCKA and CCKB receptor subtypes both mediate the effects of CCK-8 on myenteric neurons in the guinea-pig ileum. *Journal of the Autonomic Nervous System* **67** (1-2): 51-59. doi: 10.1016/S0165-1838(97)00092-1
- [41] SMITH, B. (1970): Disorders of myenteric plexus. *Gut* **11** (3): 271-274. doi: 10.1136/gut.11.3.271
- [42] SONG, Z., BROOKES, M., RAMSEY, G.A., COSTA, M. (1997): Characterization of myenteric interneurons with somatostatin immunoreactivity in the guinea/pig small intestine. *Neuroscience* **80** (3): 907-923. doi: 10.1016/S0306-4522(96)00605-7

- [43] SPÂNGÉUS A, SUHR O, EL-SALHY M. (2000): Diabetic state affects the innervation of gut in an animal model of human type 1 diabetes. *Histology and Histopathology* **15**: 739–744. doi: 10.1016/S0306-4522(96)00605-7
- [44] THOMPSON, R.J., DORAN, J.F., JACKSON, P., DHILLON, A.P., RODE, J. (1983): PGP 9.5 - a new marker for vertebrate neurons and neuroendocrine cells. *Brain Research* **278** (1-2): 224-228. doi: 10.1016/0006-8993(83)90241-X
- [45] WEDEL, T., ROBlick, U., GLEISS, J., SCHIEDECK, T., BRUCH, H.P., KÜHNEL, W., KRAMMER, H.J. (1999): Organization of the enteric nervous system in the human colon demonstrated by wholemount immunohistochemistry with special reference to the submucous plexus. *Annals of Anatomy* **181** (4): 327-337. doi: 10.1016/S0940-9602(99)80122-8
- [46] ZANONI, J.N., DE MIRANDA NETO, M.H., BAZOTTE, R.B., DE SOUZA., R.R. (1997): Morphological and quantitative analysis of the neurons of the myenteric plexus of the cecum of streptozotocin-induced diabetic rats. *Arquivos de Neuro-Psiquiatria* **55** (4): 696–702. doi: 10.1590/S0004-282X1997000500004

